Invasive Ductal Carcinoma Breast: How Neoadjuvant Chemotherapy Affects the Status of Estrogen Receptor, Progesterone Receptor and HER2/Neu-A Tertiary Care Centre Study

Pathology Section

SWASTI SHUBHAM¹, PRATIBHA MAAN², MONIKA SINGH³, MINAKSHI BHARDWAJ⁴

ABSTRACT

Introduction: Determination of Estrogen Receptor (ER), Progesterone Receptor (PR) and HER2/neu in primary Invasive Ductal Carcinoma (IDC) breast is the standard of care parameter for determining treatment options. Whether or not Neoadjuvant Chemotherapy (NAC) affects the receptor status is still an unanswered question.

Aim: To compare immunohistochemical (IHC) profiles of ER, PR and HER2/neu in primary IDC breast before and after NAC to assess the subsequent effects on receptor status.

Materials and Methods: Thirty two patients diagnosed with primary IDC breast who had a previous breast core biopsy with complete IHC profile followed by NAC and Modified Radical Mastectomy (MRM) were included. For each case demographic and histologic data was collected, including age, grade, amount of necrosis post NAC and IHC panel for ER, PR and HER2/ neu in core biopsies. The same IHC panel was applied on Post NAC MRM specimen. Pre- and post NAC IHC expression was compared.

Results: Patients ranged from 30 years to 75 years in range. ER, PR and HER2/neu status of core biopsies and MRM specimen were compared and overall agreement was noted. Comparison for each receptor was done using McNemar's test and significance was calculated. There was no statistically significant difference in ER and Her2/neu expression between pre- and post-NAC specimens. However, a statistically significant loss of PR expression was noted between the two groups.

Conclusion: Accurate determination of ER, PR and Her2/ neu status in primary IDC breast is important to guide further treatment. Change in receptor status post NAC may warrant corresponding change in hormonal therapy.

Keywords: Immunohistochemistry, Mastectomy, Prognosis

INTRODUCTION

Management of patients with primary IDC breast is based on several clinical and histological prognostic factors. These include age, tumour size, lymph node involvement, histologic type, tumour grade as well as determination of ER, PR and HER2/neu expression. The use of hormone-directed therapies such as Selective Estrogen Receptor Modulators (SERMs) requires accurate determination of status of these hormone receptors. In addition, it has been found that HER2 amplification is an independent negative predictor of overall survival and time to relapse [1].

Studies have also shown beneficial effects of monoclonal antibody trastuzumab (Herceptin) in addition to chemotherapy in early Her2/ neu positive breast carcinomas [2]. NAC is used for patients with locally advanced breast carcinoma as well as for patients with metastatic or inoperable breast carcinoma to reduce tumour size and subsequently improve breast-conserving surgery rates [3].

Whether or not NAC affects the receptor status in breast carcinomas is still an unanswered question. Post NAC, a number of changes has been described in the tumour morphology [4]. These can interfere with post NAC grading of the tumour and alter prognostic assessment.

The aim of this study was to compare the IHC profiles of ER, PR and HER2/neu in primary IDC breast before and after NAC to assess the subsequent effects on receptor status. We have also evaluated the differences in morphology of tumour in core biopsies and corresponding post NAC MRM specimens.

MATERIALS AND METHODS

The present retrospective and prospective study was conducted at Department of Pathology of PGIMER and Dr RML Hospital, New Delhi, India. Eighty-nine female patients with breast carcinoma who underwent needle core biopsy with a diagnosis of IDC, Not Otherwise Specified (NOS) in a period of two years between June 2012 to May 2014 were identified from the database of Department of Pathology. Among these patients, only those who underwent NAC followed by a MRM and a complete surgical pathology report were included in the present study.

NAC regimens included combination of anthracyclines, taxanes, and alkylating agents. Transtuzumab was used for patients with HER2/neu positive core biopsies. Cases of early breast carcinoma in which NAC was not given were excluded as were those who were referred to another institute, were lost to follow up or died before surgery. Cases with incomplete surgical pathology reports of either core biopsy or mastectomy specimen were also excluded. For all the cases included in the study, consent was obtained. Ethical clearance was obtained from Internal Review Board.

Demographic and histologic data was collected, including age, grade, amount of necrosis post NAC and IHC panel for ER, PR and HER2/neu in core biopsies.

All the cases were reviewed and tumours were graded in both pre and post NAC specimens according to Nottingham Histologic Score system (the Elston-Ellis modification of Scarff-BloomRichardson grading system). Post chemotherapy changes in the post-NAC MRM specimen were noted. The same IHC panel of ER, PR and HER2/neu was applied on residual tumours in post NAC MRM specimens. The IHC stained slides of both, pre- and post-NAC specimens were evaluated under light microscopy by a single pathologist for uniformity.

For ER and PR scoring, staining of >10% of tumours cells was taken as positive while <10% was taken as negative. For HER2, scoring was done as follows: no staining=0, weak and incomplete membranous staining in tumour cells=1+, moderate, complete membranous staining in at least 10% of invasive tumour cells or intense, incomplete membrane staining in 30% or less of tumour cells=2+, strong, complete membranous staining in more than 30% of tumour cells=3+. IDC with a score of 0 and 1+ was considered negative while those with a score of 2+ and 3+ were considered positive.

The expression of ER, PR and Her2/neu and tumour grades assigned to core biopsies and post NAC MRM specimens were compared. Percent positivity for each receptor was calculated in both pre- and post- chemotherapy cases. Comparison between the two groups was done by McNemar's test using SPSS software. Significance was defined at p< 0.05.

RESULTS

After fulfillment of exclusion criteria, the final sample size was 32. Patients ranged from 30 years to 75 years (mean=49 years). On histological grading of pre NAC biopsies, 9/32 (28%) were Grade I, 16/32 (50%) were Grade II and 7/32 (22%) were Grade III.

Among the post NAC specimens, 14 (44%) could not be graded due to marked NAC induced changes. Among cases with marked NAC induced changed, 7 (50%) were Grade II and 7 (50%) were Grade III on core biopsy. These changes were not observed in any case with Grade I tumour in core biopsy. Among the MRM tumours that could be graded, 16 cases (50%) retained the same grade while two cases showed a higher grade than the pre NAC biopsy. Five (16%) of the cases showed >10% tumour necrosis.

On immunohistochemical examination, among pre-NAC biopsies, 18 (56%) were ER-positive, 16 (50%) were PR-positive and 10 (31%) were Her-2 neu positive. In Post NAC specimens, 18 (56%) were ER-positive, 7 (22%) were PR-positive and 7 (22%) were Her-2 neu positive. There was no statistically significant difference in ER and Her2/neu expression between Pre- and Post-NAC specimens. However, a statistically significant loss of PR expression was noted between the two groups. [Table/Fig-1] shows percent positivity of ER, PR and Her2/neu in pre- and post-NAC specimens. [Table/Fig-2] shows post-NAC change in ER, PR and Her2 status. Post chemotherapy loss of PR was seen in ten cases and only one case showed gain. [Table/Fig-3] shows a triple positive IDC with post chemotherapy loss of PR.

In 44% of cases significant chemotherapy related changes were observed. These changes included cytomorphological changes in malignant cells, most common being dyscohesion, cytoplasmic vacuolization, nuclear vacuolization, multinucleation, large bizzare hyperchromatic nuclei and karyorrhexis. Among stromal changes, extensive collagenization and hyalinization were most common. In two cases, stromal neovascularization was also noted [Table/ Fig-4].

DISCUSSION

Present day management of Primary IDC include determination of Hormone receptors and Her2 status to assess the utility of hormonedirected therapies such as SERMs and of monoclonal antibody trastuzumab (Herceptin) [1,2]. The prognosis of breast carcinoma is predicted on the basis of several parameters. However, as the treatment options are evolving, a need for change in approach to determine these factors is being felt.

Marker	Pre NAC positive	Post NAC positive	p-value	
ER (n=32)	18 (56%)	18 (56%)	0.75	
PR (n=32)	16 (50%)	7 (22%)	0.04	
Her2/neu (n=32)	10 (31%)	7 (22%)	0.51	
[Table/Fig-1]: Comparison of pre- and post-NAC status of ER, PR and Her2/neu in breast carrinomas				

IHC Marker	Cases showing Post-chemo- therapy loss of staining	Cases showing Post-chemo- therapy gain of staining
ER	2	2
PR	10	1
Her2/neu	4	1

[Table/Fig-2]: Number of cases showing a change in the ER, PR and Her2/neu status after NAC.

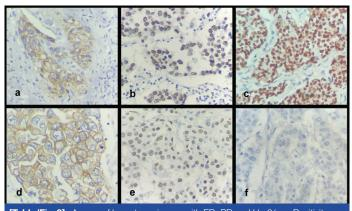

[Table/Fig-3]: A case of breast carcinoma with ER, PR and Her2/neu Positivity on Pre-NAC Breast core biopsy showed loss of PR positivity on IHC in Post-NAC MRM specimen from the same patient: a-c) Her2/neu, ER and PR respectively in breast core biopsy; d-f) Her2/neu, ER and PR respectively in MRM. Note the loss of PR staining in MRM. (40X)

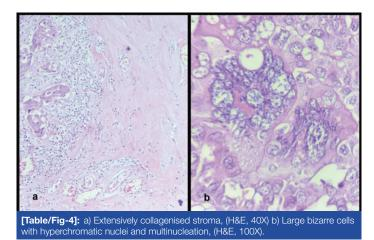

Several authors have noted a change in hormone receptor status after NAC, but without any clear consensus [5-8]. A study by Kinsella MD et al., on 38 patients showed statistically significant loss of PR after NAC while ER and Her2/neu did not show any significant change [5]. Kasami M et al., in their study, found a statistically significant negative change in PR status in 28.8% of patients (n=173) but no significant change in ER was noted after neoadjuvant chemotherapy [6]. Their findings are similar to the present study. In contrast, statistically significant changes in hormone receptor status of primary breast carcinomas following NAC have been reported by Taucher S et al., in a series of 214 patients. According to their study, 14% demonstrated a statistically significant loss of expression of ER in the post treatment final surgical specimen while 51.7% showed a significant loss of PR expression when compared with matched controls [7]. Pedrini JL et al., found weak correlation of Her2/neu and prolactin receptors between pre and post NAC specimens, but no changes in ER or PR receptors [8]. Arens N et al., studied 25 patients and reported no significant differences in expression

patterns of ER or PR following neoadjuvant chemotherapy on comparison with matched control patients who did not received neoadjuvant chemotherapy. Though there were rare cases in both groups in which hormone receptor expression changed in the final surgical specimen when compared with the initial core biopsy, these changes were not found to be statistical significance [9].

In our study, statistically significant loss of PR positivity was noticed after NAC. However, ER and Her-2 neu receptors did not show any significant change. This reduction in PR could be in part due to differential tumour sampling between the core biopsy and the final surgical specimen or chemotherapy selective cytotoxicity of PR-expressing cells. According to Pedrini JL et al., clonal selection of tumours cells may occur due to chemotherapy resulting in differences between the IHC expression in pre- and post- NAC samples [8]. They also suggested that different chemotherapeutic agents used in the above studies may account for widely variable results. This hypothesis gains some supported by the observation that the present study as well as the studies by Kinsella MD et al., and Kasami N et al., which used combination chemotherapeutic agents showed loss of PR in post NAC specimens [5,6]. On the other hand, Pedrini JL et al., used anthracyclin based chemotherapy and showed no change in ER and PR [8]. However, these hypotheses have not been verified and further studies are needed. In addition, the manner in which the change in this receptor status affects the treatment of breast carcinoma patients remains to be evaluated in a clinical setting.

Extensive post-NAC changes have been described in breast carcinomas [4,10-13]. These morphological changes may interfere with accurate histological grading of breast carcinomas. Such a grade may not have a prognostic significance [14]. A possible solution is to use the grade assigned to the core biopsies. In the present study, out of 18 post-NAC cases in which grading was possible, 16 (89%) showed the same grade. However, two cases showed a higher grade. This can be explained by much lesser amount of tumour present in biopsy as compared to MRM specimen and increase in cytological atypia after NAC.

LIMITATION

We did not receive any Invasive Lobular Carcinoma (ILC) during the period of the study and therefore Post NAC changes in ILC cannot be commented upon. The exact mechanism of loss of PR receptors was also outside the scope of this study and requires further investigation.

CONCLUSION

Since, accurate determination of ER, PR and Her2/neu status in primary IDC breast is important to guide further treatment, changes in receptor status post NAC may warrant corresponding change in hormonal therapy. Reevaluation of ER, PR and Her2/neu status after NAC seems to be required to guide further adjuvant therapy. In addition, post NAC changes in tumour morphology can interfere with grading and its prognostic significance. Therefore, assessment of tumour grade in pre NAC core biopsy itself assumes a greater significance.

REFERENCES

- Harris L, Fritsche H, Mennel R, Norton L, Ravdin P, Taube S, et al. American Society of Clinical Oncology 2007 update of recommendations for the use of tumour markers in breast cancer. J Clin Oncol. 2007;25:5287-312.
- [2] Baselga J, Perez EA, Pienkowski T, Bell R. Adjuvant trastuzumab: A milestone in the treatment of HER-2-positive early breast cancer. Oncologist. 2006;11:4-12.
- [3] Liu SV, Melstrom L, Yao K, Russell CA, Sener SF. Neoadjuvant therapy for breast cancer. J Surg Oncol. 2010;101:283-91.
- [4] Aktepe F, Kapucuoglu N, Pak I. The effects of chemotherapy on breast cancer tissue in locally advanced breast cancer. Histopathology. 1996;29:63-67.
- [5] Kinsella MD, Nassar A, Siddiqui MT, Cohen C. Estrogen receptor (ER), progesterone receptor (PR), and HER2 expression pre- and post- neoadjuvant chemotherapy in primary breast carcinoma: A single institutional experience. Int J Clin Exp Pathol. 2012;5(6):530-36.
- [6] Kasami M, Uematsu T, Honda M, Yabuzaki T, Sanuki J, Uchida Y, et al. Comparison of estrogen receptor, progesterone receptor, and Her-2 status in breast cancer pre- and post- neoadjuvant chemotherapy. Breast. 2008;17:523-27.
- [7] Taucher S, Rudas M, Gnant M, Thomanek K, Dubsky P, Roka S, et al. Sequential steroid hormone receptor measurements in primary breast cancer with and without intervening primary chemotherapy. Endocr Relat Cancer. 2003;10:91-98.
- [8] Pedrini JL, Savaris RF, Schorr MC, Cambruzi E, Grudzinski M, Zettler CG. The effect of neoadjuvant chemotherapy on hormone receptor status, HER2/neu and prolactin in breast cancer. Tumouri. 2011;97(6):704-10.
- [9] Arens N, Bleyl U, Hildenbrand R. Her2Neu, p53, Ki67, and hormone receptors do not change during neoadjuvant chemotherapy in breast cancer. Virch Arch. 2005;446:489-96.
- [10] Khanna AK, Saxena SK, Khanna S, Kumar A. Histopathological changes following anterior chemotherapy in advanced breast cancer. Indian J Cancer. 1990;272:109-15.
- [11] Rasbridge SA, Gillett CE, Seymour AM, Patel K, Richards MA, Rubens RD, et al. The effects of chemotherapy on morphology, cellular proliferation, apoptosis and oncoprotein expression in primary breast carcinoma. Br J Cancer. 1994;70:335-41.
- [12] Aktepe F, Kapucuoglu N, Pak I. The effects of chemotherapy on breast cancer tissue in locally advanced breast cancer. Histopathology. 1996;29:63-67.
- [13] Sethi D, Sen R, Parshad S, Khetarpal S, Garg M, Sen J. Histopathologic changes following neoadjuvant chemotherapy in various malignancies. Int J App Basic Med Res. 2012;2:111-16.
- [14] Gupta R, Arora R, Sharma A, Dinda AK. Chemotherapy induced cytomorphologic changes in breast carcinoma: A potential diagnostic challenge for the histopathologist. Indian J Pathol Microbiol. 2009;52:583-85.

PARTICULARS OF CONTRIBUTORS:

- 1. Assistant Professor, Department of Pathology, People's College of Medical Sciences, Bhopal, Madhya Pradesh, India.
- 2. Assistant Professor, Department of Pathology, SMS Medical College and Hospital, Jaipur, Rajasthan, India.
- 3. Senior Resident, Department of Pathology, PGIMER and Dr. RML Hospital, New Delhi, India.
- 4. Professor, Department of Pathology, PGIMER and Dr. RML Hospital, New Delhi, India.

NAME, ADDRESS, E-MAIL ID OF THE CORRESPONDING AUTHOR:

Dr. Swasti Shubham,

Assistant Professor, Department of Pathology, People's College of Medical Sciences, Bhanpur, Bhopal-462023, Madhya Pradesh, India. E-mail: swasti.shubham@gmail.com

FINANCIAL OR OTHER COMPETING INTERESTS: None.

Date of Submission: Apr 04, 2017 Date of Peer Review: Apr 19, 2017 Date of Acceptance: Apr 29, 2017 Date of Publishing: Jul 01, 2017